

# Two Rare Benign Lesions on <sup>18</sup>F-FDG PET/CT: Peliosis Hepatis and SANT

<sup>18</sup>F-FDG PET/BT'de Saptanan İki Nadir Benign Lezyon: Peliosis Hepatis ve SANT

■ Ediz Beyhan¹, 
■ Ahu Senem Demiröz², 
■ İbrahim Taşkın Rakıcı³, 
■ Tevfik Fikret Çermik¹, 
■ Esra Arslan¹

<sup>1</sup>University of Health Sciences Türkiye, İstanbul Training and Research Hospital, Clinic of Nuclear Medicine, İstanbul, Türkiye <sup>2</sup>İstanbul University-Cerrahpaşa, Cerrahpaşa Faculty of Medicine, Department of Pathology, İstanbul, Türkiye <sup>3</sup>University of Health Sciences Türkiye, İstanbul Training and Research Hospital, Clinic of Radiology, İstanbul, Türkiye

#### **Abstract**

Peliosis hepatis (PH) and sclerosing angiomatoid nodular transformation of the spleen are uncommon benign lesions. Diagnosis can be difficult in some patients. Herein, we present the case of a 28-year-old woman referred with abdominal pain who had spleen lesions. <sup>18</sup>F-fluorodeoxyglucose (FDG) positron emission tomography/computed tomography revealed multiple non-FDG avid lesions in the liver and hypermetabolic lesions in the spleen. In addition, abdominal magnetic resonance imaging was performed. Histopathology revealed sclerosing angiomatoid nodular transformation in the spleen and PH in the liver.

Keywords: Peliosis hepatis, splenic lesions, liver lesions, <sup>18</sup>F-FDG PET/CT, SANT

### Öz

Peliosis hepatis (PH) ve dalağın sklerozan anjiomatoid nodüler transformasyonu nadir görülen benign lezyonlardır. Bazı olgularda tanısı zor olabilir. Bu olguda karın ağrısı şikayeti ile başvuran 28 yaşında, multipl dalak lezyonları saptanan hastayı sunuyoruz. <sup>18</sup>F-florodeoksiglikoz (FDG) pozitron emisyon tomografisi/bilgisayarlı tomografide, karaciğerde çok sayıda FDG tutulumu göstermeyen lezyonlar ve dalakta hipermetabolik lezyonlar izlendi. Ayrıca hastaya batın manyetik rezonans görüntüleme yapıldı. Histopatolojik inceleme ile dalakta sklerozan anjiomatoid nodüler transformasyon ve karaciğerde PH saptandı.

Anahtar kelimeler: Peliosis hepatis, splenik lezyonlar, karaciğer lezyonları, <sup>18</sup>F-FDG PET/BT, SANT

Address for Correspondence: Ediz Beyhan MD, University of Health Sciences Türkiye, İstanbul Training and Research Hospital, Clinic of Nuclear Medicine, İstanbul, Türkiye

Phone: +90 212 459 68 02 E-mail: edizbeyhan@gmail.com ORCID ID: orcid.org/0000-0001-6833-4830 Received: 21.03.2023 Accepted: 29.05.2023



Copyright® 2024 The Author. Published by Galenos Publishing House on behalf of the Turkish Society of Nuclear Medicine.
This is an open access article under the Creative Commons Attribution-NonCommercial-NoDerivatives 4.0 (CC BY-NC-ND) International License.

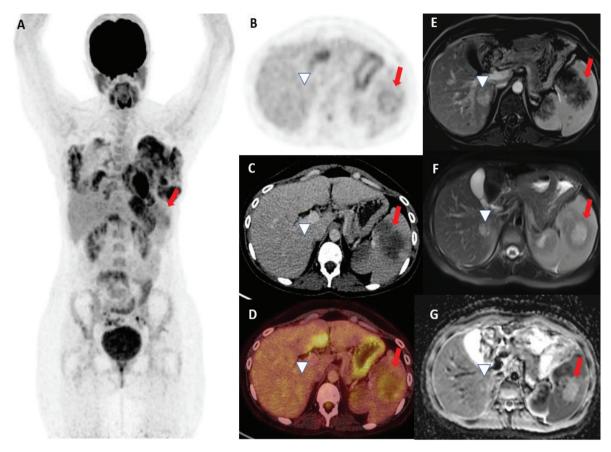

**Figure 1.** A 28-year-old breastfeeding woman presented with abdominal pain. The patient was referred with multiple spleen lesions for <sup>18</sup>F-fluorodeoxyglucose (<sup>18</sup>F-FDG) positron emission tomography/computed tomography (PET/CT) for suspicion of lymphoma. In PET/CT images, multiple hypodense lesions were observed in spleen axial CT slices (C, arrow). These lesions showed peripheral lacy mild FDG uptake on PET and PET/CT [maximum standardized uptake value (SUV<sub>max</sub>): 4.7] (A, B, D, arrow). In addition, subcapsular multiple hypodense lesions were observed in the liver in axial CT slices and showed no FDG uptake in PET and PET/CT (B, C, D, arrowhead). Multiple intensity projection images showed intense FDG uptake in the bilateral breast parenchyma due to breastfeeding. Abdominal magnetic resonance imaging (MRI) showed multiple hypointense lesions with septa and peripheral enhancement on the T1 delayed phase and hyperintense lesions on the T2 fast spin echo in the spleen (E, F, arrow). In addition, multiple lesions in the liver showed hyperintense increasing contrast enhancement on the T1 delayed phase (E, arrowhead), hyperintense on T2 fast spin-echo (F), and restricted diffusion (G, arrowhead).

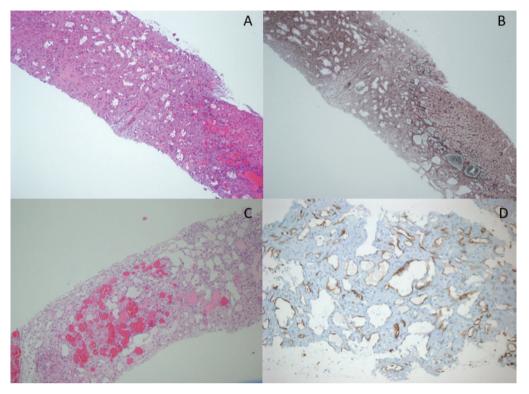

**Figure 2.** Liver biopsy revealed loss of the parenchyma, proliferated capillary vascular structures within the nodular area characterized by fibrosis in the liver (A, H&E, x200), and reticular fibrosis surrounding the capillary vascular bed (B, reticulin dye x200), and PH diagnosis. In spleen biopsy, pathological examination determined by sclerosing angiomatoid nodular transformation (SANT) showed that vascular capillary proliferation was seen in the spleen (C H&E, x200). The lesion's immunohistochemical staining was positive for CD34 (D, x400). SANT is a benign rare splenic lesion characterized by vascular multi-nodules and presents asymptomatic or abdominal pain (1). SANT in the spleen has a few cases with <sup>18</sup>F-FDG PET/CT showing mild to moderate hypermetabolism (2,3). Peliosis hepatis (PH) is rare, and its etiology includes infections, steroids, and organ transplantation, in some cases unknown (4). PH is an uncommon vascular condition characterized by multiple, randomly distributed, blood-filled cavities throughout the liver. The cavities usually range between a few millimeters and 3 cm in diameter (5). It can be challenging to differentiate PH from malignancy or infectious pathologies because of nonspecific radiologic findings. MRI findings of SANT have been described as T1 hypointense, T2 hyperintense, and peripheral and septal contrast enhancement, known as the spoke wheel pattern (6,7). Isometabolic or hypermetabolic uptake patterns in PH on <sup>18</sup>F-FDG PET/CT have been reported in the literature (7,8). Asymptomatic and small lesions can be followed, but surgery is recommended for SANT and PH (4). Both pathologies could mimic malignancy, but SANT showed false positive uptake in this case. Faint and peripheral uptake patterns could be descriptive of SANT on <sup>18</sup>F-FDG PET/CT.

#### **Ethics**

Informed Consent: Patient consent was obtained.

## **Authorship Contributions**

Surgical and Medical Practices: A.S.D., E.B., İ.T.R., T.F.Ç, E.A., Concept: E.A., T.F.Ç, E.B., A.S.D., İ.T.R., Design: T.F.Ç, E.A., E.B., A.S.D., İ.T.R., Data Collection or Processing: İ.T.R., E.B., A.S.D., T.F.Ç, E.A., Analysis or Interpretation: E.A., T.F.Ç, E.B., A.S.D., İ.T.R., Literature Search: E.B., E.A., A.S.D., İ.T.R., T.F.Ç, Writing: E.B., E.A., A.S.D., İ.T.R., T.F.C.

**Conflict of Interest:** No conflicts of interest were declared by the authors.

**Financial Disclosure:** The authors declare that this study has received no financial support.

## References

- Sangiorgio VFI, Arber DA. Non-hematopoietic neoplastic and pseudoneoplastic lesions of the spleen. Semin Diagn Pathol 2021;38:159-164.
- Zhang ZB, Li L. Splenic sclerosing angiomatoid nodular transformation in a patient with right renal carcinoma: A case report. Asian J Surg 2021;44:396-397.
- Feng YM, Huang YC, Tu CW, Kao WS, Tu DG. Distinctive PET/CT features of splenic SANT. Clin Nucl Med 2013;38:e465-e466.
- 4. Dave YA, Gupta A, Shah MM, Carpizo D. Liver haematoma as a presentation of peliosis hepatis. BMJ Case Rep 2019;12:e226737
- Holmes JA, Chung RT. Hepatitis C. In: Feldman M, Friedman LS, Brandt LJ (eds). Sleisenger and Foltran's Sleisenger and Fordtranis Gastrointestinal and Liver Disease: Pathophysiology, Diagnosis, Management. Canada, Elsevier, 2021;1243-1283.
- Imamura Y, Nakajima R, Hatta K, Seshimo A, Sawada T, Abe K, Sakai S. Sclerosing angiomatoid nodular transformation (SANT) of the spleen:

- a case report with FDG-PET findings and literature review. Acta Radiol Open 2016;5:2058460116649799.
- Seo M, Lee SH, Han S, Sung C, Son DH, Lee JJ. Peliosis hepatis shows isometabolism on (18)F-FDG PET/CT: two case reports. Nucl Med Mol Imaging 2014;48:309-312.
- 8. Levin D, Hod N, Anconina R, Ezroh Kazap D, Shaco-Levy R, Lantsberg S. Peliosis hepatis simulating metastatic liver disease on FDG PET/CT. Clin Nucl Med 2018;43:e234-e236.