

A Rare Case of "Periportal Cuffing" as an Incidental Finding on ¹⁸F-FDG PET/CT

¹⁸F-FDG PET/BT'de İnsidental Olarak Saptanan Nadir Bir "Periportal Cuffing" Olgusu

- Burak Demir¹, Elgin Özkan¹, Seda Kaynak Şahap², Gizem Sütçü¹, Ceyda Tuna Kırsaçlıoğlu³, Çiğdem Soydal¹,
- © Ömer Suat Fitoz², © Aydan Kansu Tanca³, © Emel Ünal⁴
- ¹Ankara University Faculty of Medicine, Department of Nuclear Medicine, Ankara, Türkiye
- ²Ankara University Faculty of Medicine, Department of Radiology, Ankara, Türkiye
- ³Ankara University Faculty of Medicine, Department of Pediatrics, Division of Pediatric Gastroenterology, Ankara, Türkiye
- ⁴Ankara University Faculty of Medicine, Department of Pediatrics, Division of Pediatric Oncology, Ankara, Türkiye

Abstract

A 7-year-old boy with known diagnosis of hereditary spherocytosis and ulcerative colitis was referred for ¹⁸F-fluorodeoxyglucose (¹⁸F-FDG) positron emission tomography/computed tomography after detection of a 28 mm lesion suspicious for malignancy in spleen on upper abdomen magnetic resonance imaging (MRI). As an incidental finding, a moderately increased uptake of ¹⁸F-FDG was observed in periportal region with no definable mass. MRI revealed compatible findings with "periportal cuffing" as described on ultrasonography.

Keywords: Periportal cuffing, fluorodeoxyglucose, positron emission tomography, magnetic resonance imaging

Öz

Bilinen herediter sferositoz ve ülseratif kolit tanısı olan 7 yaşında erkek hastaya dalakta 28 mm boyutlu malignite şüpheli lezyon görülmesi sebebiyle ¹⁸F-florodeoksiglukoz (¹⁸F-FDG) pozitron emisyon tomografisi/bilgisayarlı tomografi uygulanmıştır. İnsidental bir bulgu olarak periportal bölgede karşılığında tanımlanabilen bir lezyon olmayan artmış ¹⁸F-FDG tutulumu izlenmiştir. Manyetik rezonans görüntülemede ise aynı bölgede daha önce ultrasonografide tanımlanan "periportal cuffing" ile uyumlu bulgular saptanmıştır.

Anahtar kelimeler: Periportal cuffing, florodeoksiglukoz, pozitron emisyon tomografi, manyetik rezonans görüntüleme

Address for Correspondence: Burak Demir MD, Ankara University Faculty of Medicine, Department of Nuclear Medicine, Ankara, Türkiye

Phone: +90 555 817 07 10 E-mail: 4burakfe@gmail.com ORCID ID: orcid.org/0000-0002-0966-9988

Received: 18.01.2023 Accepted: 13.03.2023



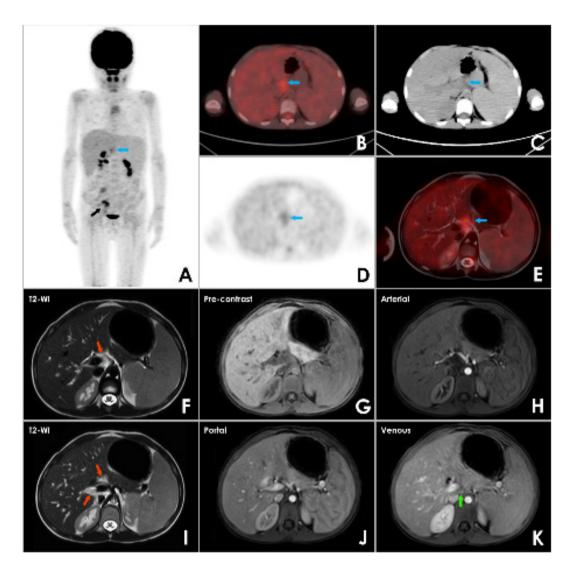

Figure 1. A 7-year-old boy with known diagnosis of hereditary spherocytosis and ulcerative colitis was referred for ¹⁸F-fluorodeoxyglucose (¹⁸F-FDG) positron emission tomography/computed tomography (PET/CT) after detection of a 28 mm lesion in spleen on upper abdomen magnetic resonance imaging (MRI). The lesion was hypointense on all MRI sequences and no pathological ¹⁸F-FDG uptake was detected in PET/CT. Also, there was increased uptake localized to the right colon segment can be observed on MIP (**A**) in the right lower quadrant of abdomen (black arrow) which could be associated with ulcerative colitis. However, as an incidental finding, a moderately increased uptake (blue arrows) of ¹⁸F-FDG was observed in periportal region on MIP (**A**) and transaxial (**B**, **C**, **D**) images with no definable mass. On the light of the ¹⁸F-FDG PET/CT, retrospective evaluation of previous MRI revealed periportal hyperintensity (red arrows) on T2-weighted images (**F**, **I**) compatible with "periportal cuffing" as described on ultrasonography. Dynamic contrast-enhanced imaging (**G**, **H**, **J**, **K**) showed a progressive contrast enhancement (green arrow) in periportal area. Extrahepatic biliary system was normal and magnetic resonance cholangiopancreatography findings were negative for the primary sclerosing cholangitis. On fusion images of PET/CT and T2-weighted images (**E**) it can be clearly seen that increased ¹⁸F-FDG uptake on periportal region corresponds to periportal hyperintensity on MRI.

Ulcerative colitis is a chronic inflammatory disease of bowel and is characterized by mucosal inflammation of colon and rectum (1). Also, it is known that ulcerative colitis is associated with primary sclerosing cholangitis and pericholangitis (2,3,4). Echo-rich periportal cuffing (ErPC) is a rare ultrasonographic finding which can be seen in patients with hepatitis, inflammatory bowel diseases (IBD) and liver transplants. It is theorized that ErPC is caused by lymphatic fluid obstructing periportal tissue but also can be a result of inflammation of periportal zones in patients with IBD (5,6). IBD can also cause aberrant cell migration from the intestinal mucosa into the portal system via enterohepatic circulation, which can result in hyperechogenic periportal cuffing (5,6). It is known that inflammatory and infectious pathologies can be imaged with ¹⁸F-FDG PET/CT. Also, in literature there are studies that suggest ¹⁸F-FDG PET/CT can be used for assessing disease activity in IBD (7,8,9,10). Even though there are multiple reports of ¹⁸F-FDG PET/CT in IBD, to the best of our knowledge, there is no report of periportal cuffing associated with increased ¹⁸F-FDG uptake in literature and it is not defined in benign conditions that exhibits increased ¹⁸F-FDG uptake (11).

Ethics

Informed Consent: Patient consent was obtained.

Peer-review: Internally peer-reviewed.

Authorship Contributions

Surgical and Medical Practices: B.D., E.Ö., S.K.Ş., G.S., C.T.K., Ö.S.F., A.K.T., E.Ü., Concept: B.D., E.Ö., C.T.K., Ç.S., Ö.S.F., A.K.T., E.Ü., Design: B.D., A.K.T., E.Ü., Data Collection or Processing: B.D., S.K.Ş., G.S., Ç.S., Ö.S.F., Analysis or Interpretation: B.D., E.Ö., S.K.Ş., G.S., C.T.K., Ç.S., Ö.S.F., Literature Search: B.D., E.Ö., C.T.K., Writing: B.D., E.Ö.

Conflict of Interest: No conflict of interest was declared by the authors.

Financial Disclosure: The authors declared that this study has received no financial support.

References

- Ordás I, Eckmann L, Talamini M, Baumgart DC, Sandborn WJ. Ulcerative colitis. Lancet 2012;380:1606-1619.
- Van Der Have M, Oldenburg B. Is Ulcerative Colitis Associated With Primary Sclerosing Cholangitis an Undertreated Condition? Inflamm Bowel Dis 2020;26:780-781.
- de Vries AB, Janse M, Blokzijl H, Weersma RK. Distinctive inflammatory bowel disease phenotype in primary sclerosing cholangitis. World J Gastroenterol 2015;21:1956-1971.

- Palmela C, Peerani F, Castaneda D, Torres J, Itzkowitz SH. Inflammatory Bowel Disease and Primary Sclerosing Cholangitis: A Review of the Phenotype and Associated Specific Features. Gut Liver 2018 12:17-29.
- Neesse A, Huth J, Heumann T, Michl P, Steinkamp M, Gress TM, Görg C, Kunsch S. Echo-rich and echo-poor periportal cuffing: pole position for inflammatory bowel diseases. Ultraschall Med 2008;29:633-638.
- Neesse A, Heumann T, Görg C, Kiessling A, Klose KJ, Gress TM, Steinkamp M. Periportal cuffing in inflammatory bowel diseases: mystery of stars and stripes. Inflamm Bowel Dis 2010;16:1275-1276.
- Ahmadi A, Li Q, Muller K, Collins D, Valentine JF, Drane W, Polyak S. Diagnostic value of noninvasive combined fluorine-18 labeled fluoro-2-deoxy-D-glucose positron emission tomography and computed tomography enterography in active Crohn's disease. Inflamm Bowel Dis 2010;16:974-981.
- Meisner RS, Spier BJ, Einarsson S, Roberson EN, Perlman SB, Bianco JA, Taylor AJ, Einstein M, Jaskowiak CJ, Massoth KM, Reichelderfer M. Pilot study using PET/CT as a novel, noninvasive assessment of disease activity in inflammatory bowel disease. Inflamm Bowel Dis 2007;13:993-1000.
- Lemberg DA, Issenman RM, Cawdron R, Green T, Mernagh J, Skehan SJ, Nahmias C, Jacobson K. Positron emission tomography in the investigation of pediatric inflammatory bowel disease. Inflamm Bowel Dis 2005;11:733-738.
- 10. Brodersen JB, Hess S. FDG-PET/CT in Inflammatory Bowel Disease: Is There a Future? PET Clin 2020;15:153-162.
- Altini C, Lavelli V, Ruta R, Ferrari C, Nappi AG, Pisani A, Sardaro A, Rubini G. Typical and atypical PET/CT findings in non-cancerous conditions. Hell J Nucl Med 2020;23:48-59.