

# Isolated Castrate-resistant Prostate Cancer Metastasis to Both Adrenal Glands Detected on <sup>68</sup>Ga PSMA PET/CT

<sup>68</sup>Ga PSMA PET/BT'de Her İki Adrenal Bezde Saptanan İzole Kastrasyon Dirençli Prostat Kanseri Metastazı

Osman Kanatsız<sup>1</sup>, Filiz Özülker<sup>1</sup>, Tamer Aydın<sup>2</sup>, Tamer Özülker<sup>1</sup>

<sup>1</sup>University of Health Sciences Türkiye, İstanbul Prof. Dr. Cemil Taşcıoğlu City Hospital, Clinic of Nuclear Medicine, İstanbul, Türkiye <sup>2</sup>University of Health Sciences Türkiye, İstanbul Prof. Dr. Cemil Taşcıoğlu City Hospital, Clinic of Pathology, İstanbul, Türkiye

### Abstract

A 61-year-old male patient, who had undergone radical prostatectomy, underwent <sup>68</sup>Ga labeled prostate-specific membrane antigen (PSMA) positron emission tomography/computerized tomography (PET/CT) for evaluation of suspected biochemical recurrence of prostate cancer (PCa). PET/CT scan showed increased <sup>68</sup>Ga PSMA expressions in hypodense mass lesions in both adrenal gland localizations. An adrenal gland tru-cut biopsy was performed for the right side, which showed poor-differentiated carcinoma metastases associated with the patient's high-grade PCa. As far as we could determine based on an extensive literature search, this is the second case in which isolated adrenal metastasis was detected by <sup>68</sup>Ga PSMA PET/CT study in a patient with PCa.

Keywords: Prostate cancer, <sup>68</sup>Ga PSMA PET/CT, adrenal metastasis

## Öz

Radikal prostatektomi geçirmiş 61 yaşındaki erkek hastaya, şüpheli biyokimyasal prostat kanseri (PCa) nüksünün değerlendirilmesi için <sup>68</sup>Ga etiketli prostat spesifik membran antijeni (PSMA) pozitron emisyon tomografisi/bilgisayarlı tomografi (PET/BT) yapıldı. PET/BT taraması, her iki adrenal bez lokalizasyonunda hipodens kitle lezyonlarında <sup>68</sup>Ga PSMA ekspresyonlarında artış gösterdi. Sağ taraf için, hastanın yüksek dereceli PCa'sı ile ilişkili kötü diferansiye karsinom metastazları gösteren bir adrenal bez tru-cut biyopsisi yapıldı. Geniş bir literatür taraması ile tespit edebildiğimiz kadarıyla bu, PCa'lı bir hastada <sup>68</sup>Ga PSMA PET/BT çalışması ile izole adrenal metastaz saptanan ikinci olgudur.

Anahtar kelimeler: Prostat kanseri, 68Ga PSMA PET/BT, adrenal metastazı

Address for Correspondence: Filiz Özülker Assoc. Prof., University of Health Sciences Türkiye, İstanbul Prof. Dr. Cemil Taşcıoğlu City Hospital, Clinic of Nuclear Medicine, İstanbul, Türkiye

Phone: +90 554 693 78 80 E-mail: fozulker@gmail.com ORCID ID: orcid.org/0000-0003-2075-1429 Received: 01.05.2022 Accepted: 15.02.2023



©Copyright 2023 by the Turkish Society of Nuclear Medicine / Molecular Imaging and Radionuclide Therapy published by Galenos Publishing House. Licensed by Creative Commons Attribution-NonCommercial-NoDerivatives 4.0 (CC BY-NC-ND) International License.

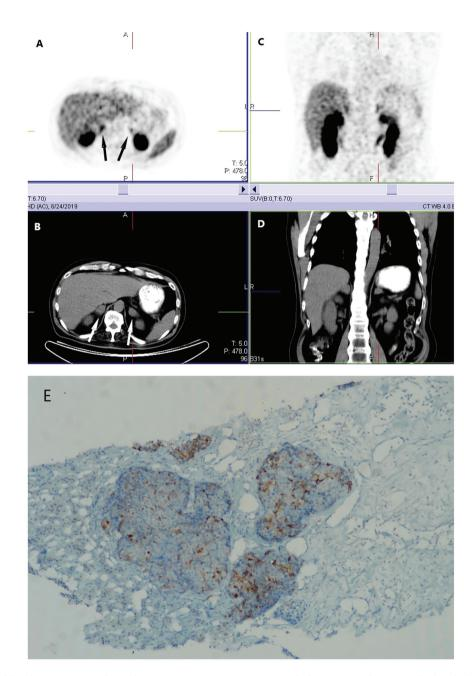

**Figure 1.** A 61-year-old male patient was admitted to our positron emission tomography/computerized tomography (PET/CT) unit for evaluation of suspected biochemical recurrence of prostate cancer (PCa) in June 2019. The patient had undergone radical prostatectomy in February 2017 and had been treated with adjuvant chemotherapy and external radiotherapy for Gleason 4+5 grade and T3BN1M0 stage prostate adenocarcinoma. He has been followed by androgen deprivation therapy. After a recent elevation in his prostate specific antigen (PSA) levels, the patient was scanned with <sup>68</sup>Ga labeled prostate-specific membrane antigen (PSMA) PET/CT. Axial **(A, B)** (arrows) and coronal **(C, D)** slices of PET and CT showed increased <sup>68</sup>Ga PSMA expressions in hypodense mass lesions in both adrenal gland localizations [maximum standardized uptake value (SUV<sub>max</sub>) for right adrenal gland: 7.3, SUV<sub>max</sub> for left adrenal gland: 4,6]. Other than those, there were not any other pathological findings. The results were found suspicious for metastatic involvement, hence magnetic resonance imaging scan was performed. It identified metastatic mass lesions in the adrenal glands; 40x18 mm. on the right and 32x20 mm on the left side. An adrenal gland tru-cut biopsy was performed for the right side, which showed poor-differentiated carcinoma metastases associated with the patient's high-grade PCa. A tumoral infiltration containing solid groups of prominent macronuclei is seen in the fibrous desmoplastic stroma (E; 100x high-power field). While immunohistochemical staining in tumoral cells was positive for PSA, it was negative for inhibin, Melan A, and Pax 8. The tumor is surrounded by adrenal cortical tissue. Adrenal metastasis of PCa is relatively rare when compared to

the other visceral metastatic sites and is detected in 13-15% of metastatic cases (1,2). In an analysis of 74,826 patients with metastatic PCa, kidney, and adrenal were involved in 0.3% of patients with a single-site metastasis (3). Detection of single-site metastasis of the adrenal gland is crucial, since metastasectomy may provide a durable biochemical response, and improve progression-free survival in men with oligometastatic PCa (4).

PET/CT scan with <sup>68</sup>Ga PSMA, owing to its exquisite sensitivity in the detection of PCa metastases, has gained widespread use for the evaluation of PCa in recent years. <sup>68</sup>Ga PSMA uptake can exhibit physiologic uptake in adrenal glands (5,6) and benign adrenal adenomas (7) causing misleading false-positive interpretations very rarely. Depending on the preliminary reports describing PSMA expression in adrenocortical carcinoma, this type of malignancy should also be taken into account while evaluating <sup>68</sup>Ga PSMA uptake in adrenal glands in PET/CT studies (8,9). As far as we could determine based on an extensive literature search, we found that there is only one report of single-lesion adrenal metastasis of PCa detected by <sup>68</sup>Ga PSMA PET/CT (10).

## Ethics

**Informed Consent:** Patient consent for the diagnostic study was obtained.

Peer-review: Internally peer-reviewed.

#### **Authorship Contributions**

Concept: O.K., F.Ö., Design: O.K., F.Ö., Data Collection or Processing: O.K., F.Ö., T.A., Analysis or Interpretation: O.K., F.Ö., T.A., T.Ö., Literature Search: O.K., F.Ö., T.Ö., Writing: O.K., F.Ö., T.Ö.

**Conflict of Interest:** No conflicts of interest were declared by the authors.

**Financial Disclosure:** The authors declare that this study has received no financial support.

#### References

- Bubendorf L, Schöpfer A, Wagner U, Sauter G, Moch H, Willi N, Gasser TC, Mihatsch MJ. Metastatic patterns of prostate cancer: an autopsy study of 1,589 patients. Hum Pathol 2000;31:578-583.
- Vinjamoori AH, Jagannathan JP, Shinagare AB, Taplin ME, Oh WK, Van den Abbeele AD, Ramaiya NH. Atypical metastases from prostate cancer: 10-year experience at a single institution. AJR Am J Roentgenol 2012;199:367-72.

- Gandaglia G, Abdollah F, Schiffmann J, Trudeau V, Shariat SF, Kim SP, Perrotte P, Montorsi F, Briganti A, Trinh QD, Karakiewicz PI, Sun M. Distribution of metastatic sites in patients with prostate cancer: A population-based analysis. Prostate 2014;74:210-216.
- Ashrafi AN, Fay C, Yip W, de Freitas DM, Nabhani J, Aron M. Durable biochemical response following adrenal metastasectomy for oligometastatic castrate-resistant prostate cancer. Urol Case Rep 2020;32:101229.
- Strele-Trieb P, Dunzinger A, Sonnberger M, Wolfsgruber J, Pichler R. Uptake of 68Ga-Prostate-Specific Membrane Antigen PET in Adrenal Gland: A Potential Pitfall. Clin Nucl Med 2018;43:50-51.
- Demirci E, Sahin OE, Ocak M, Akovali B, Nematyazar J, Kabasakal L. Normal distribution pattern and physiological variants of 68Ga-PSMA-11 PET/CT imaging. Nucl Med Commun 2016;37:1169-1179.
- 7. Law WP, Fiumara F, Fong W, Miles KA. Gallium-68 PSMA uptake in adrenal adenoma. J Med Imaging Radiat Oncol 2016;60:514-517.
- Crowley MJ, Scognamiglio T, Liu YF, Kleiman DA, Beninato T, Aronova A, Liu H, Jhanwar YS, Molina A, Tagawa ST, Bander NH, Zarnegar R, Elemento O, Fahey TJ 3rd. Prostate-Specific Membrane Antigen Is a Potential Antiangiogenic Target in Adrenocortical Carcinoma. J Clin Endocrinol Metab 2016;101:981-987.
- Arora S, Damle NA, Aggarwal S, Passah A, Behera A, Arora G, Bal C, Tripathi M. Prostate-Specific Membrane Antigen Expression in Adrenocortical Carcinoma on 68Ga-Prostate-Specific Membrane Antigen PET/CT. Clin Nucl Med 2018;43:449-451.
- Ribeiro AMB, Lima ENP, Garcia D, Bezerra SM. Single Adrenal Metastasis From Prostate Cancer Detected by 68Ga-PSMA PET/CT and Confirmed by Biopsy: A Case Report. Clin Nucl Med 2022;47:61-62.