

Meningioma Mimicking Bone Metastasis in Breast Cancer

Meme Kanserinde Kemik Metastazını Taklit Eden Menenjiom

📵 Oğuzhan Şahin, 📵 Gündüzalp Buğrahan Babacan, 📵 Tamer Özülker

University of Health Sciences Turkey, Prof. Dr. Cemil Taşcıoğlu City Hospital, Department of Nuclear Medicine, İstanbul, Turkey

Abstract

Meningiomas constitute 37% of primary central nervous system tumors and are more common in women. Also may occur with other primary malignancies, which can cause confusion with the metastasis in whole body bone scan (WBBS) imaging. A 58-year-old woman diagnosed with breast cancer was referred to the WBBS for the investigation of possible bone metastases. In the planar images, radiotracer uptake at multiple sites was detected on the anterior side of the skull base and the posterior side of the vertex of the cranium. Single photon emission computed tomography/computed tomography was performed for anatomical localization of possible metastatic lesions, and it revealed that detected accumulations of radiotracer did not belong to the bone metastases; uptakes were located at the cerebral parenchyma and the lesions in the falx cerebri. Patient history explained that she had been diagnosed with meningioma five years ago, which mimicked bone metastases in this study.

Keywords: Meningioma, bone scan, breast cancer

Öz

Menenjiomlar, primer santral sinir sistemi tümörlerinin %37'sini oluşturur ve kadınlarda daha sık görülür. Ayrıca, diğer primer malignitelere eşlik edebildiğinden tüm vücut kemik taraması (TVKT) görüntülerinde, metastaz ile karışıklığa neden olabilir. Elli sekiz yaşında meme kanseri tanısı konulan kadın hasta, olası kemik metastazlarının araştırılması amacıyla TVKT için nükleer tıp departmanına sevk edildi. Planar görüntülerde, kafa tabanının anteriorunda ve verteks bölgesinin posteriorunda multiple radyotraser akümülasyonları tespit edildi. Olası metastatik lezyonların anatomik lokalizasyonu için tek foton emisyon tomografisi/bilgisayarlı tomografi çalışması yapıldı ve saptanan radyotraser tutulumlarının kemik metastazlarına ait olmadığı, tutulumların serebral parankime ve lezyonların falks serebriye ait olduğu ortaya çıktı. Hastanın veri geçmişi, bu çalışmadaki kemik metastazlarını taklit eden bulguların, beş yıl önce konmuş olan menenjiom tanısı ile uyumlu olduğunu gösterdi.

Anahtar kelimeler: Menenjiom, kemik sintigrafisi, meme kanseri

Address for Correspondence: Oğuzhan Şahin MD, University of Health Sciences Turkey, Prof. Dr. Cemil Taşcıoğlu City Hospital, Clinic of Nuclear Medicine, İstanbul, Turkey

Phone: +90 212 314 55 55 E-mail: yunus.6489@gmail.com ORCID ID: orcid.org/0000-0001-5484-6798

Received: 25.08.2022 Accepted: 18.12.2022

Copyright 2023 by the Turkish Society of Nuclear Medicine / Molecular Imaging and Radionuclide Therapy published by Galenos Publishing House.

Licensed by Creative Commons Attribution-NonCommercial-NoDerivatives 4.0 (CC BY-NC-ND) International License.

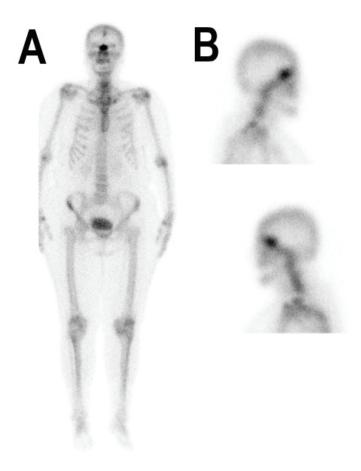

Figure 1. Anterior planar image (A) and lateral planar image (B) of a 58-year-old woman with a diagnosis of invasive ductal carcinoma presented with a complaint of shoulder pain during follow-up. Focal radiotracer uptake was observed anterior to the skull base and sagittal sinus areas.

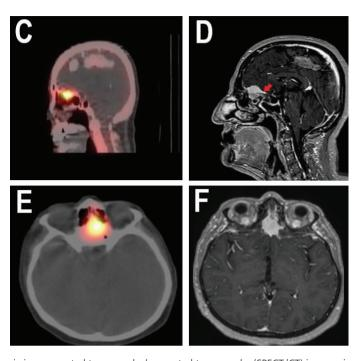

Figure 2. In the single photon emission computed tomography/computed tomography (SPECT/CT) images, increased radiotracer uptake was seen in the inferior frontal parenchymal tissue and the cerebral falx in the interhemispheric area in both sagittal and transaxial images (C, E). In the T1-weighted sagittal and transaxial magnetic resonance imaging (D, F), a well-defined homogeneously avidly enhancing extraaxial mass at the planum sphenoidale with pathognomonic "dural tail sign" was demonstrated (red arrow).

Meningiomas are 37% of primary central nervous system tumors and are more common in women (1). Meningiomas can calcify in different ways (2). Meningiomas contains progesterone receptors similar to breast cancers (3). Clinicians can refer patients to whole-body bone scintigraphy in the follow-up of breast cancer, and it is recommended for high-risk patients (4). There are studies in the literature reported that patients with breast cancer have a higher risk of developing meningioma compared to the general population. Lopez-Rivera et al. (5) showed that the incidence of meningioma was 26% higher than the normal population in their cohort study of 5,000 breast cancer patients. In this case, we would like to present that bone metastasis can be interpreted with false positivity. Radiotracer can be obtained not only in meningioma but also in diseases such as cerebral infarction, brain abscess cerebritis, and chronic subdural hematoma in the cranial area (6,7). In WBBS studies, radiotracer uptake in unusual parts of the body history of disease other than metastasis should be questioned. Also, if available, SPECT/CT may be useful in confirming the findings.

Ethics

Informed Consent: Written informed consent was obtained.

Peer-review: Externally peer-reviewed.

Authorship Contributions

Surgical and Medical Practices: T.Ö., Concept: O.Ş., G.B.B., T.Ö., Design: O.Ş., G.B.B., T.Ö., Data Collection or Processing: O.Ş., T.Ö., Analysis or interpretation: G.B.B., T.Ö., Literature Search: O.Ş., T.Ö., Writing: O.Ş., G.B.B., T.Ö.

Conflict of Interest: No conflict of interest was declared by the authors.

Financial Disclosure: The authors declared that this study received no financial support.

References

 Ogasawara C, Philbrick BD, Adamson DC. Meningioma: A review of epidemiology, pathology, diagnosis, treatment, and future directions. Biomedicines 2021;9:319.

- Chotai SP, Mrak RE, Mutgi SA, Medhkour A. Ossification in an extraintradural spinal meningioma-pathologic and surgical vistas. Spine J 2013;13:21-26.
- 3. Maiuri F, Mariniello G, de Divitiis O, Esposito F, Guadagno E, Teodonno G, Barbato M, Del Basso De Caro M. Progesterone receptor expression in meningiomas: pathological and prognostic implications. Front Oncol 2021;11:611218.
- Costelloe CM, Rohren EM, Madewell JE, Hamaoka T, Theriault RL, Yu TK, Lewis VO, Ma J, Stafford RJ, Tari AM, Hortobagyi GN, Ueno NT. Imaging bone metastases in breast cancer: techniques and recommendations for diagnosis. Lancet Oncol 2009;10:606-614.
- Lopez-Rivera V, Zhu P, Dono A, Lee S, Chen PR, Ballester LY, Sheth SA, Esquenazi Y. Increased risk of subsequent meningioma among women with malignant breast cancer. World Neurosurg 2020;139:271-285.
- 6. Wale DJ, Wong KK, Savas H, Kandathil A, Piert M, Brown RK. Extraosseous findings on bone scintigraphy using fusion SPECT/CT and correlative imaging. AJR Am J Roentgenol 2015;205:160-172.
- Brill DR. Radionuclide imaging of nonneoplastic soft tissue disorders. Semin Nucl Med 1981;11:277-288.